

A59 is an 8 year old Powder puff male. He is HW negative with severe dental Disease. He has old skin wounds with staph pyoderma that is currently being treated. He is timid but is friendly with time.



A69 is an 8 year old female. She is HW negative. She has severe dental disease with stiffler joints and a lame limp on her left side. She is able to move around with help and is very friendly.



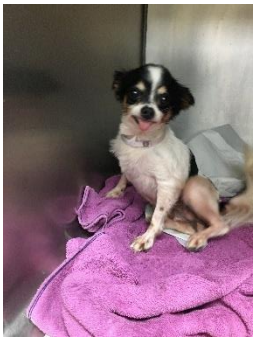

A23 is a 2 year old male Chinese crested. He is HW negative. He has a past injury to his right front leg that may require an orthopedic specialist to repair. He is under socialized and very frightened.



A24 is a 2 year old Female Chinese crested. She is HW negative. With a past broken distal ulna in her back right leg. She is very frightened and needs work on her socialization.



A185 is a 12 year old female. She has no teeth and is missing a portion of her lower jaw. She is Hw negative. Due to her eye lids being too small for her eyes she is blind in both eyes. She is very friendly and loves being held.



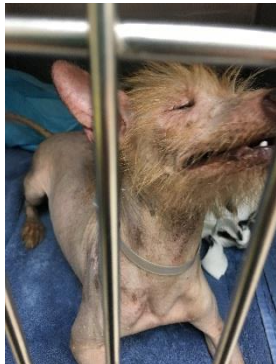

A187 is an 8 year old male. He is HW negative. He has no teeth due to severe dental disease and has some erosion on mandible and is missing a portion of lower jaw. He is very friendly.



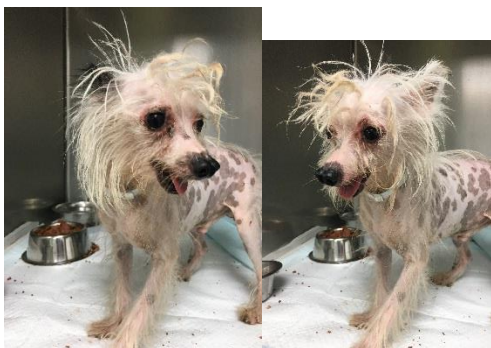

A199 is a 10 year old female. She is HW negative. She has Cataracts in both eyes and is missing a portion of her lower jaw and has no teeth. She also has nuclear sclerosis and is shy but given a moment is very friendly.



A225 is a 7 year old male. He is HW negative with a ruptured cornea. He has injected scleritis and a superficial eye corneal edema.



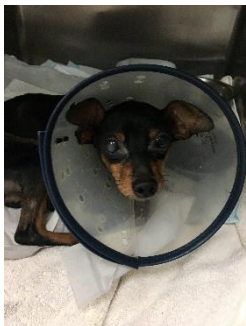

A208 is a 5 year old male with severe dental disease. He is HW Negative and extremely fearful.



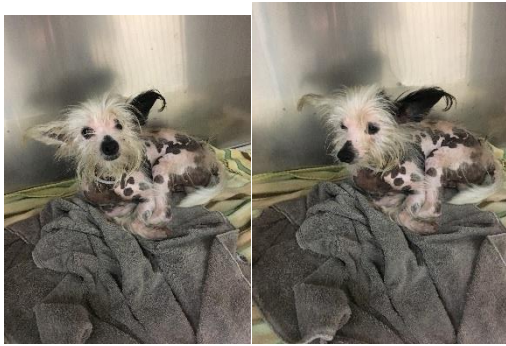

A38 is a 10 year old male with old skin wounds and staph dermatitis. He is HW negative with severe dental disease and eye anterior synechia. Timid at first but will warm up if given time.



A 156 is a 7 year old female. She is HW negative with severe dental disease. She has an infected oral cavity. She has had one canine fall out already. Her right upper mandible has bone thinning and she has cataract in the left eye and both eyes are bulging. She is shy but with proper attention will warm up.



A117 is a 4 year old female. She is HW negative and is missing a portion of lower jaw with severe dental disease. She is extremely fearful from past conditions but is not aggressive.

